

FIG. 1

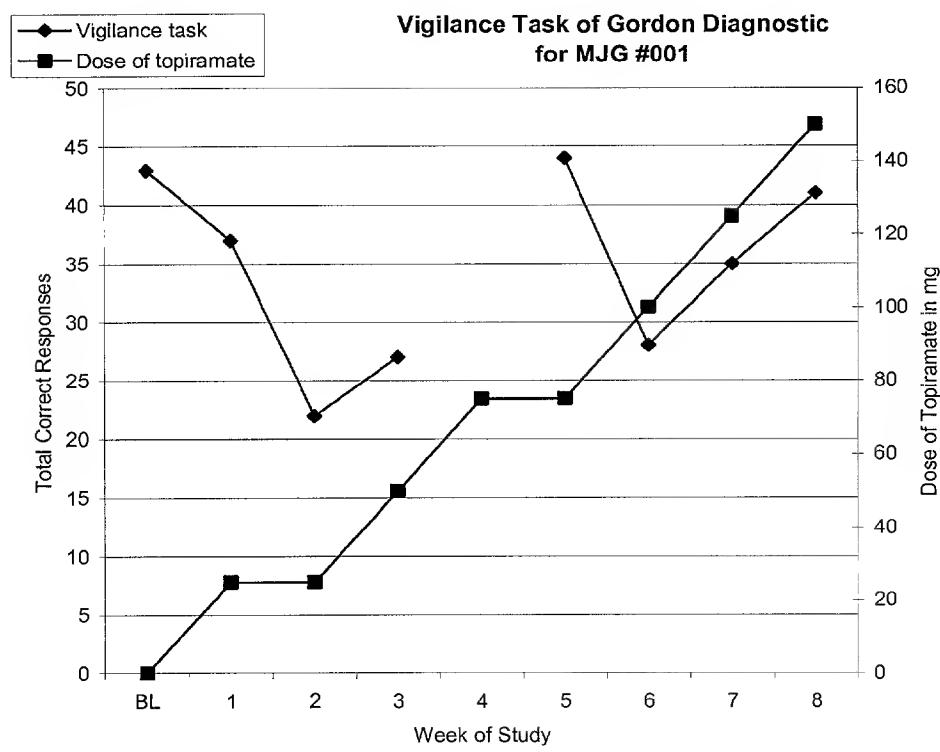

FIG. 2

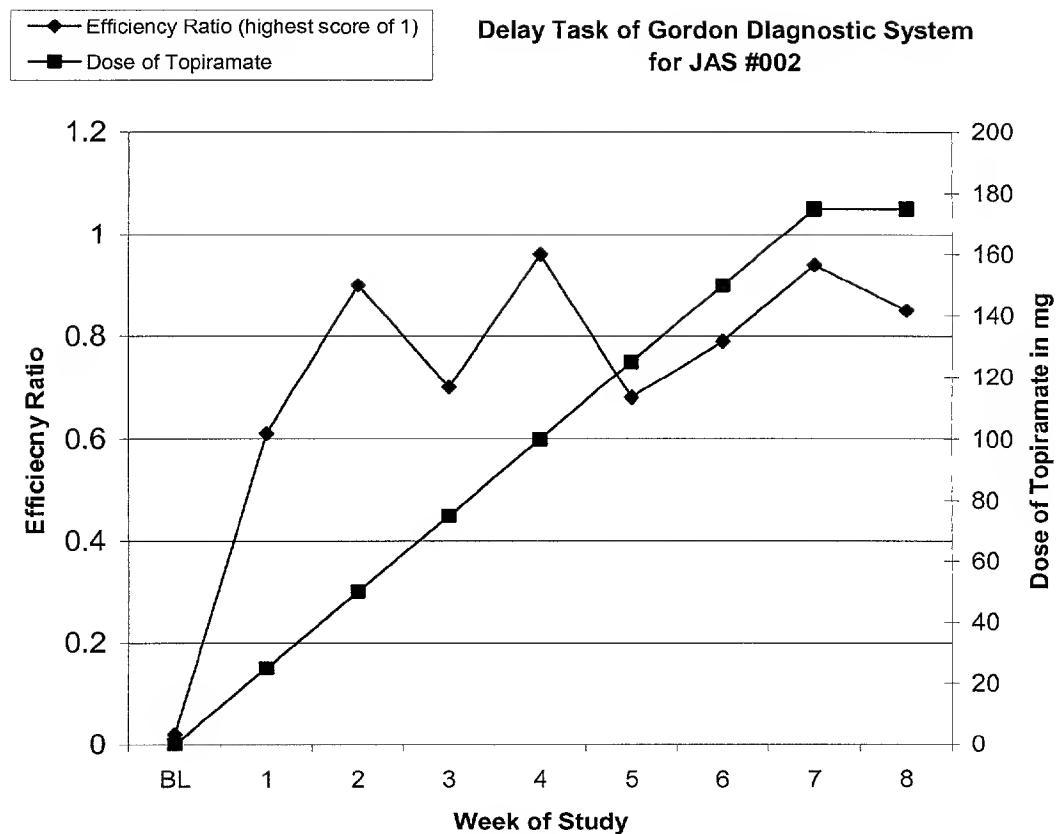

FIG. 3

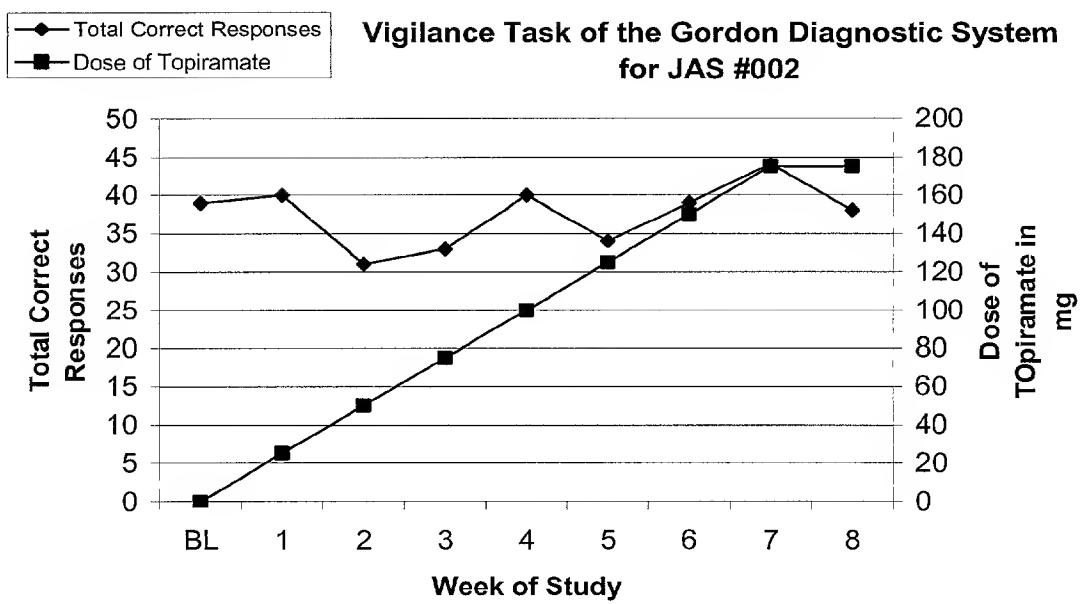

FIG. 4

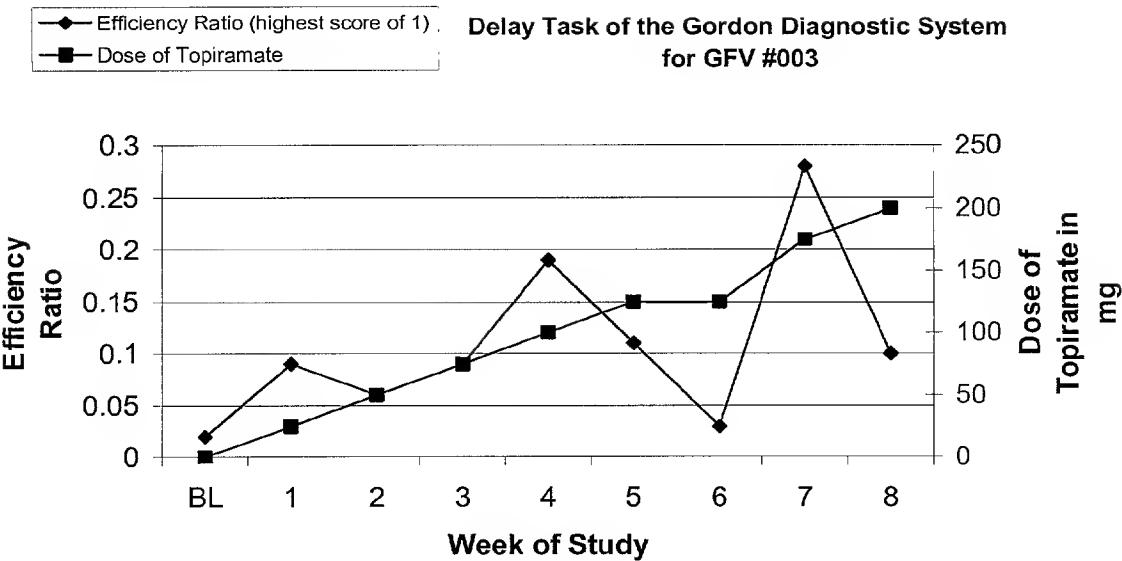

FIG. 5

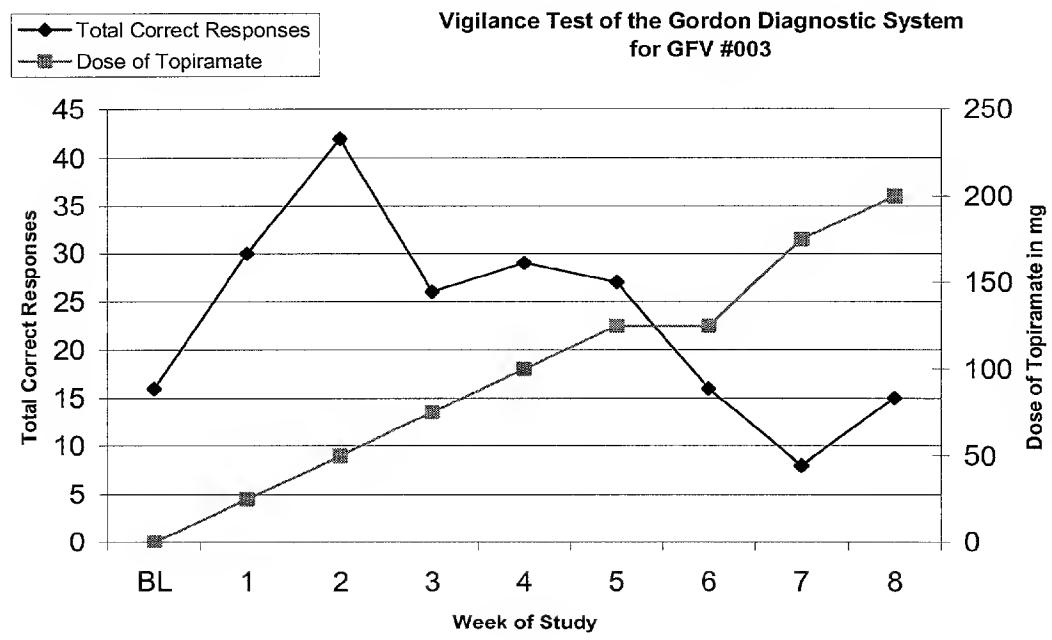

FIG. 6

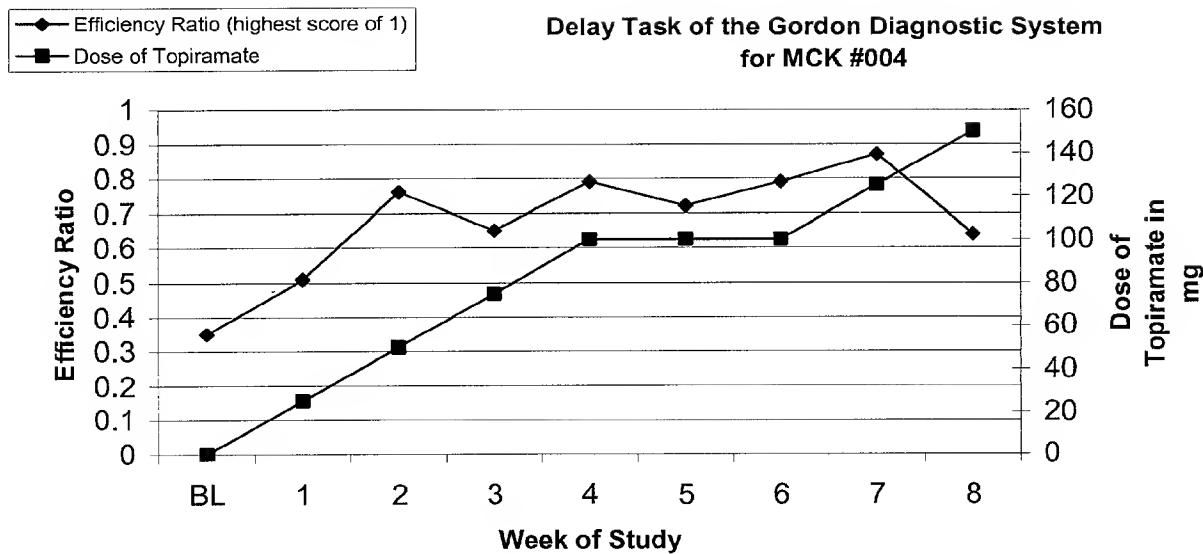

FIG. 7

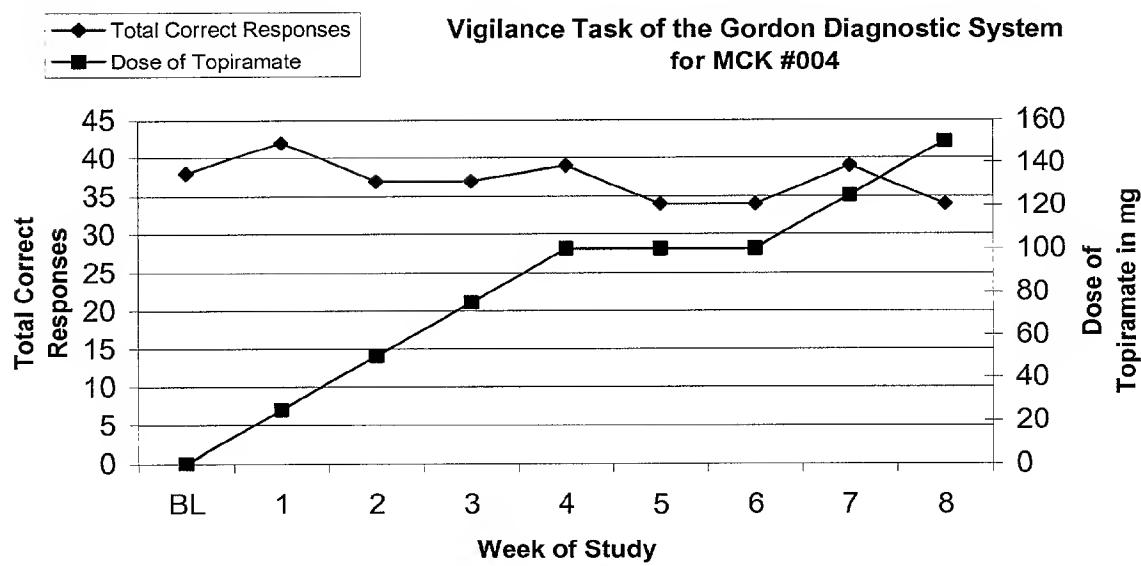

FIG. 8

FIG. 9A

GFV-003
October 30, 2000
25 mg
Patient already showing healing on left arm lesion from decreased skin picking on low dose topiramate for 1 week. This lesion had been wet and oozing 1 week prior.



FIG. 9B

GFV-003
November 6, 2000
50 mg
Patient continues showing healing on left arm lesion from decreased skin picking.



FIG. 9C

GFV-003
November 15, 2000
75 mg
Patient continuing to show healing on left arm lesion from decreased skin picking on topiramate as this close up to the lesion shows.



FIG. 9D

GFV-003
November 21, 2000
100 mg
Patient with completely healed over lesion on left arm from decreased skin picking on topiramate.

FIG. 10A

MJG-001
October 27, 2000
75 mg
**Patient's right arm skin lesion
which had been completely open
and wet approximately 1 1/2 months
earlier shows healing with her
decreased skin picking on
topiramate**



FIG. 10B

MJG-001
November 15, 2000
125 mg
**Patient's skin is continuing to
heal with decreased skin picking
on topiramate.**



FIG. 10C

MJG-001
November 20, 2000
125 mg
**Patient's skin is showing significant
healing with decreased skin picking
on topiramate for approximately 2
months.**

FIG. 11A

FIG. 11B



FIG. 12A

FIG. 12B

FIG. 13A

FIG. 13B



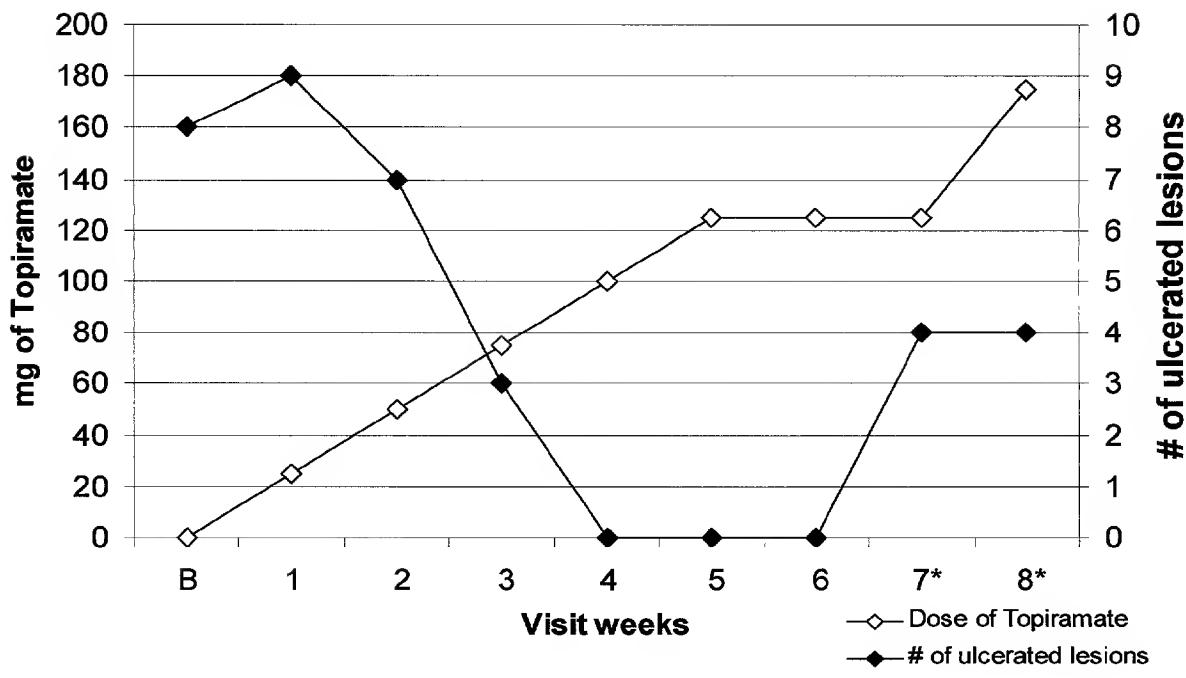

* lesions smaller than previous ones and appeared to result after insect bites

FIG. 14



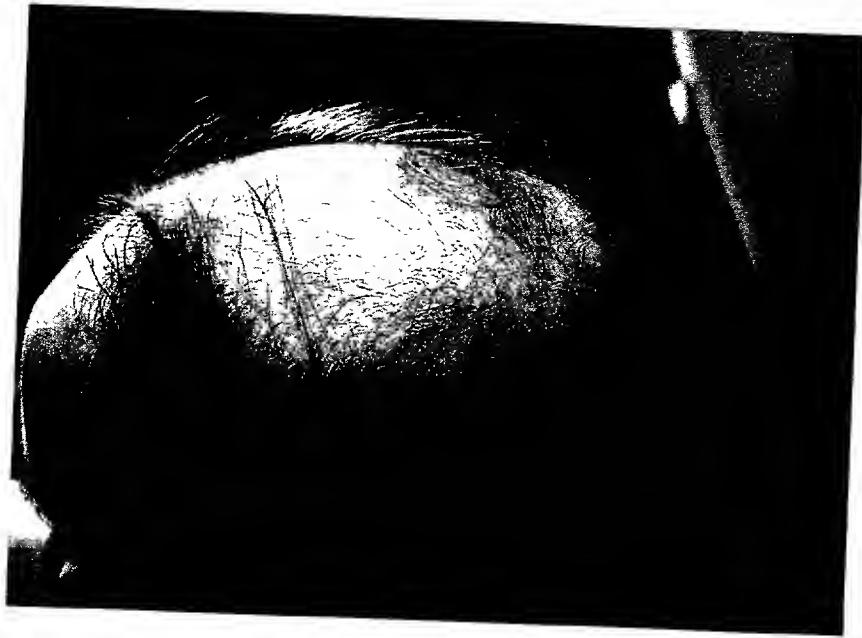

FIG. 15A



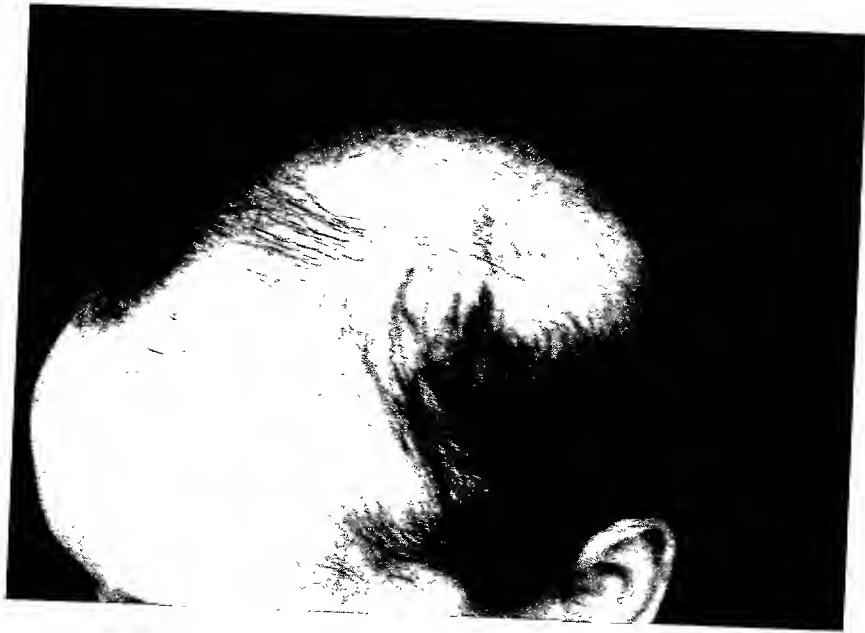

FIG. 15B

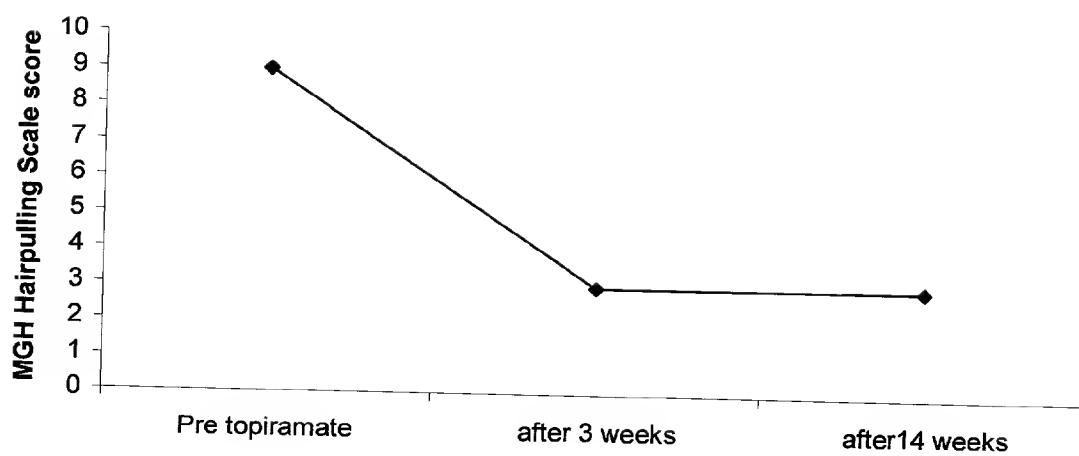

FIG. 16

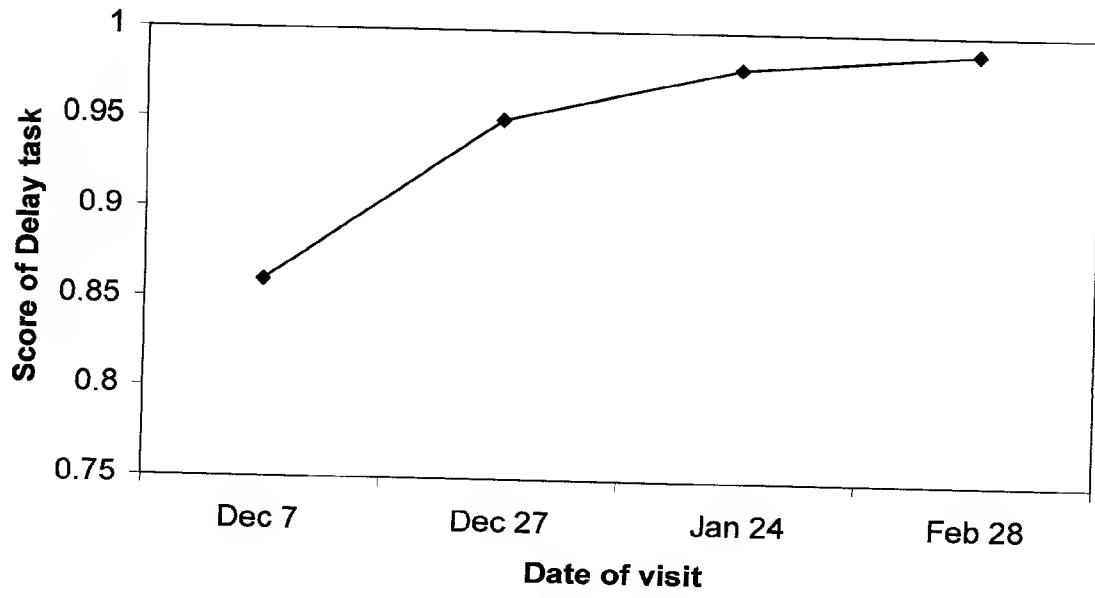

FIG. 17

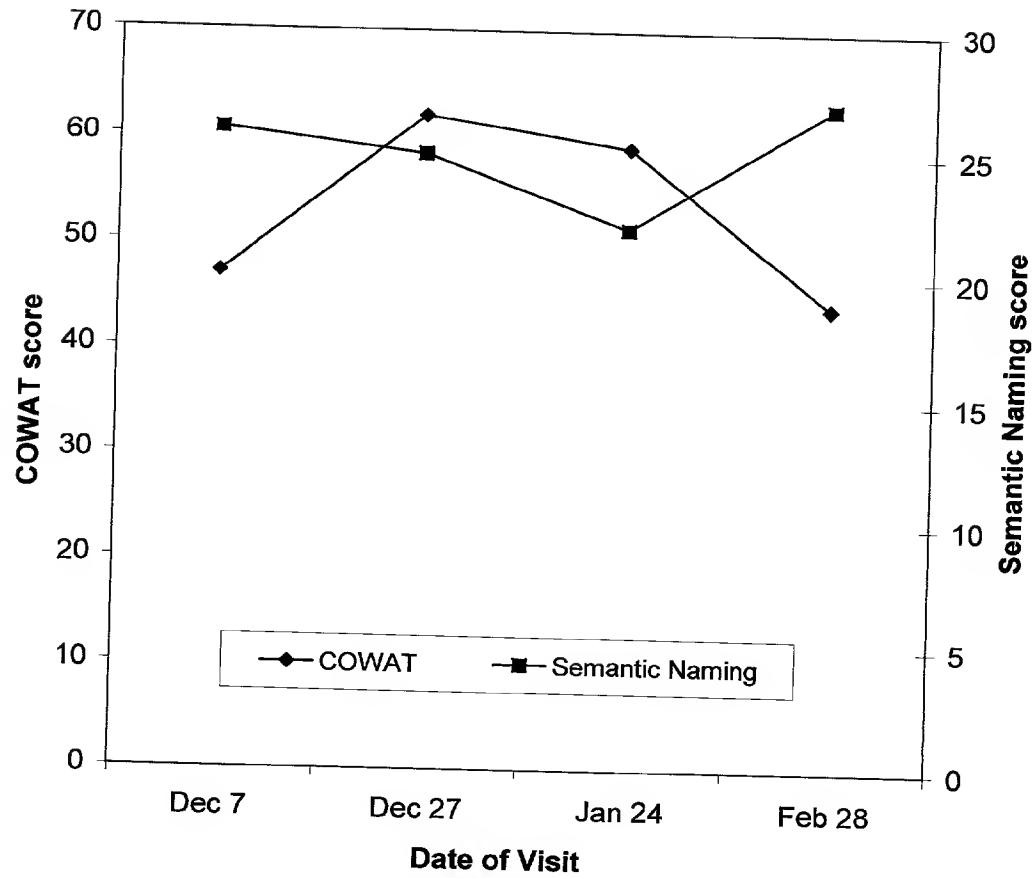

FIG. 18